EAST POINT COLLEGE OF MEDICAL SCIENCES & RESEARCH CENTER

113, JNANA PRABHA CAMPUS, BIDARA HALLI, VIRGO NAGAR POST.,BANGALORE-560049
Phones:7866911911.,

ABARK.

INSURANCE/CASH LESS

ADMISSION RECORD

Name of the Patient	:	MR No	: 202610130934
HUSBAND's Name	: W/O MUNIVENKATAPPA	IP No	: 2635136
Marital Status	: MARRIED		
Age/Gender/Religion	: 65 Y FEMALE		
Address	: JULLPALYA	Corporate	:
		Ward/Bed No.	: MEDICINE - FEMALE
City	: CHIKBALAPUR	Department	: GENERAL MEDICINE-2
Phone No.	: 7022392074	Date of Admission	: 13-Oct-2026 4:54 pm
Occupation	:	Date of Discharge	:
Medico Legal Case	: NONE		

AUTHORISATION FOR MEDICAL/SURGICAL TREATMENT

I / We hereby given consent for admission, Performance of any Diagnostic Examination, Medication, Procedures as may be deemed advisable in the course of this hospitalisation.

Signature of Patient/ Attendant : Patient

ce of attendant : Name & Relationship : Date : 13/10/26

ವೈದ್ಯಕೀಯ ಮತ್ತು ಶಸ್ತ್ರ ಚಿಕಿತ್ಸೆಗೆ ಅನುಮತಿ

ನಾನು/ನಾವು ಈ ಮೇಲ್ಕಂಡ ದಾಖಲಾತಿಗೆ, ರೋಗ ಲಕ್ಷಣದ ಪರೀಕ್ಷೆಗೆ, ಔಷಧಿಯನ್ನು , ಶುಶ್ರೂಷೆಯ ಅವಧಿಯಲ್ಲಿ ಅಗತ್ಯ ಬಂದ ಯಾವುದೇ ಚಿಕಿತ್ಸೆಗೆ ಒಪ್ಪಿಗೆ ನೀಡುತ್ತೇನೆ / ನೀಡುತ್ತೇವೆ.

ರೋಗಿಯ / ಸಹಾಯಕನ ಸಹಿ :

ರೋಗಿಯ ಸಹಾಯಕ ಆದಲ್ಲಿ ಹೆಸರು ಮತ್ತು ಸಂಬಂಧ : ತಾರೀಖು

Admission Clerk : HARSHITHA J Signature :

Final Diagnosis :

1. ICD Code :
2. ICD Code :
3. ICD Code :

ICD Code :

ICD Code :

cedures Performed :

Code :

Code :

Code :

Code :

Code :

lt : Recovered/ Improved/ Unchanged/ Discharges Against Medical Advice/ Expired/ Discharge on Request

se of Death - Cause of Death

rge :

gn Ward In-Charge Sign Signature of Party on Discharge

2610130934

EAST POINT HOSPITAL
Bidarahalli, Virgonagar Post, Bangalore - 560 049

F/EPH/MRD/39

HISTORY AND PHYSICAL EXAMINATION

Patient's Name :

Age / Sex : 6Y Y

MRD No. :

Name of the Doctor/Unit : GMR

Date of Admission : 13/10/20

IP No. : 2635136

Source of History / Informant : self

Chief Complaint :

C/O Breathlessness since 1year
aggravated 2 days back

C/O Cough c̄ Expectoration x 1year

C/O multiple joint pain x 1year

History of Presenting Illness :

Patient was Apparently Alright 1year back then She developed developed Complains of Breathlessness which was insidious in onset & gradually progressive. Initially breathlessness was not effecting day to day activity but now she feels breathlessness on day to day Activity.

C/O cough c̄ Expectoration. Cough was sudden in onset. ~~developed~~ Expectoration is scanty in Amount & greenish in colour.

C/O multiple joint pain initially involving knee joint now also elbow joint

No H/O chest pain, palpitation, Blurring of vision.

No H/O orthopnea, PND No H/O loose motion / Vomiting

HISTORY AND PHYSICAL EXAMINATION

Past History :

No known comorbidities

H/o Admission for febrile illness & treated
↓
details Not Available

Family History :

Nothing contributory

Personal History / Exercise / Diet History :

Habits

No habits

Diet → Mixed

Apetite → ~~Normal~~ Reduced

Sleep → Adequate

Bowel & Bladder → Regular Bowel & Bladder Emptying Movements

Treatment History / Drug Allergy :

Not on Any treatment.

Menstrual History (For Females) :

⊖ Attained menopause

GENERAL EXAMINATION

65 year old female well built & well Nourished

Weight :___Kgs Height :___cms Temperature :___°F Pulse: 92 bpm Respiration : 22 cms BP: 120/80 mmhg

Pallor − Edema + Icterus − Lymphadenopathy − Cynosis − clubbing −

SPO_2 → 97% at RA

SYSTEMIC EXAMINATION

Cardio Vascular system

S1 S2 ⊕

No murmur

Respiratory System

B/L AE ⊕

B/L occasional basal creps ⊕ in ISA

Abdomen/Genital/Rectal

All flanks move Equally with respiration.

Soft, Non tender

Bowel sounds heard

Neurology/Psychiatry

– Consious, Oriented

→ HMF

Sensory } Intact
Motor

LOCAL EXAMINATION

NoFND

PROVISIONAL DIAGNOSIS

1) Breathlessness ↓ Evaluation.

2) ~~B/L~~ ~~Knee~~ Joint Pain ↓ Evaluation (? Osteo Arthritis)

CARE PLAN

Investigations

CBC

LFT

RFT

S/E

U/A

Chest X Ray (PA View)

Sputum AFB

Sputum Truenat

Sputum C/S

Treatment Plan

1) Inj. Optineuron 1 Amp in 100 ml NS 0—1—0

2) Inj. Pan 40 mg 1—0—0 (IV)

3) Tab Naproxen 500 mg SOS

4) T. Azee 500 mg 1—0—0

5) T. Pulmoclear 1—0—1

6) Neb- Duolin 1—0—1
Budecort 1—0—1

7) T. Azee 500 mg 1—0—0

Date & Time

Doctor's Name & Signature

F/MRD/EPH/40

EAST POINT HOSPITAL
Bidarahalli, Virgonagar Post, Bangalore - 560 049

DOCTOR'S PROGRESS NOTES

Patient's Name : Age : 65 Y Sex : F. HOSP. ID : 2635136

Consultant : GMV

Date and Time	Examination and Treatment Notes
14/10/26 9:00 AM	C/S/B GMV Imp :- 1) Breathlessness ↓ Evaluation (? OAD) (? infective Etiology) 2) ⊕ joint pain ↓ Evaluation (? OA) → Patient reviewed O/E BP - 120/70 mmHg PR - 90 bpm RR - 21 cpm SpO2 - 96% @ RA GRBS - 98 mg/dl S/E CVS = S1 S2 ⊕ No murmur R/S = B/L AE ⊕ B/L occasional fine crepts ⊕ in ISA P/A = soft, Non Tender CNS = conscious, oriented.

Note : Please sign all the Notes

DOCTOR'S PROGRESS NOTES

Patient's Name :
Age : 65y Sex : F HOSP. ID : 2635136

Consultant :

Date and Time	Examination and Treatment Notes
	Advice
1)	Inj Pan 40mg IV 1-0-0
2)	Tab B-Complex 0-1-0
3)	Tab Naproxen 500mg SOS → 1-0-1
4)	Tab pulmoclear 1-0-1
D1 5)	Tab Azee 500mg 1-0-0
6)	Neb Duolin 1-0-1 Budecort 1-0-1
7)	Treat investigation
8)	

(Dr. Omkar)

Note : Please sign all the Notes

Patient's Name :

Age : 65y **Sex :** F **HOSP. ID :** 2635136

Consultant :

Date and Time	Examination and Treatment Notes
14/10/26 4 PM	C/S/B GM - V

Imp:- ① Breathlessness ↓ Evaluation
? OAD

② Joint Pain ↓ Evaluation
?OA

S/E

CVS:- S_1S_2 ⊕
No murmurs

CNS:- conscious
Alert
Oriented.

PA :- soft, Non Tender

RS :- B/L AE ⊕

O/E

BP :- 120/80 mmHg
PR :- 97 bpm
SpO_2 :- 97% @ RA

Adviсe

- Continue Same Treatment
- To send RA factor, TSH, FT_3, FT_4
- To do CXR PA and ① Hand X Ray.

(Dr. Omkar)

Note : Please sign all the Notes

F/MRD/EPH/40

DOCTOR'S PROGRESS NOTES

Patient's Name :

Age 65 y **Sex** F **HOSP. ID :** 2635136

Consultant :

Date and Time	Examination and Treatment Notes
15/10/26 9:00 AM	C/S/B UMT Imp> 1) ? DAD 2> ? RA → Pt reviewed → No fresh complain
RFT U= 20 c = 0.81 S/E Na=144 K= 4.01 Cl= 112 RBS 84 CBC Hb 11.6 TC=5.7 PLT 1.96 L MCV= 83 MCH= 28	O/E BP=110/80mmHg PR=66bpm SPO2= 99% on RA RR= 18/min S/E RS= B/L AE ⊕ B/L occasional fine creps ⊕ in ISA P/A= Soft, non tender CVS → S1 S2 ⊕ No murmur CNS= conscious oriented

Note : Please sign all the Notes

Patient's Name :

Age :

Sex :

HOSP. ID :

Consultant :

Date and Time	Examination and Treatment Notes
	Advice
1)	Inj Pan 40mg IV 1-0-0 ~~at~~] stop
2)	Tab B-complex 0-1-0
3)	Tab Naproxen SR 500mg 1-0-1
4)	Tab pulmoclear 1-0-1
5)	Tab Azee 500mg 1-0-0
6)	Neb [Duolin 1-0-1 Budecort 1-0-1
7)	Trace RA, ESR, TFT reports.
8)	Ortho opinion, x-Ray reporting.
9)	Ophthal opinion for Bull's Eye ~~[illegible]~~ maculopathy ~~[illegible]~~ (Dr. Omkar),
10)	Plan to start HCQ 200mg 1-0-1

Note: Please sign all the Notes

mi Sreekanth

l Medicine

EAST POINT HOSPITAL
Bidarahalli, Virgonagar Post, Bangalore - 560 049

F/MRD/EPH/40

DOCTOR'S PROGRESS NOTES

Patient's Name :
Age : 67y Sex : female HOSP. ID :

Consultant : GM I

Date and Time	Examination and Treatment Notes
15/10/26 2:00pm	C/S/B GM I Imp: 1) ? OAD 2) ? RA Case reviewed O/E BP : 110/70 mmHg PR : 66 bpm SPO_2 : 98% on RA S/E CVS - S1 S2 (+) RS - B/L AE (+) P/A - soft CNS - conscious Alert Advice : continue same treatment

Dr.

Note : Please sign all the Notes

DOCTOR'S PROGRESS NOTES

Patient's Name :

Age : 65y Sex : F HOSP. ID :

Consultant : Ortho-4

Date and Time	Examination and Treatment Notes
15/10/26	C/S/B- ortho-4

- Thanks for reference
- History noted.

c/o Pain in Ⓛ hand (occassional)
No H/o Radiating pain in U/L or L/L.

O/E - 1) Extension deformity of middle (PIP) finger.
2) Flexion deformity of 4th & 5th digit at PIP joint.

Xray shows → 1) malunited oblique # of proximal phalanx of middle finger
2) Xray shows No signs of foreign body (cannula).

~~Adv~~:-

1) RAF - Negative
2) ESR - 18 mm/hr
3) Creat - 0.81 mg/dl.

L/E of knee :-
- B/L medial joint line tenderness
- Active toe movements - present
- Distal pulses felt

Note : Please sign all the Notes

DOCTOR'S PROGRESS NOTES

Patient's Name :

Age : 65y Sex : F HOSP. ID :

Consultant :

Date and Time	Examination and Treatment Notes
16/10/26	C/S/B GMI Imp :- ~~Breathlessness~~ - Acute bronchitis. - ? RA O/E BP :- 110/60mmHg SpO_2 :- 97% ↓RA PR :- 77 bpm RR :- 18cpm S/E CVS :- $S_1 S_2$ ⊕ PA :- soft Non Tender. CNS :- conscious, Alert, Oriented. RS :- B/L AE ⊕ B/L crepts ISA +

Note : Please sign all the Notes

F/MRD/EPH/40

DOCTOR'S PROGRESS NOTES

Patient's Name :
Age : 65 Y Sex : F HOSP. ID :

Consultant :

Date and Time	Examination and Treatment Notes
16/10/26 5 PM	C/S/B GM V Imp: Acute Bronchitis ? RA O/E BP: 110/60 mmHg PR: 72 bpm SPO_2: 97% on RA S/E CVS: $S_1 S_2$ ⊕ RS: B/L AE ⊕ B/L ISA crepts ⊕ P/A: soft, non tender CNS: alert, concious, oriented. Advice: Continue same treatment Dr. Vaishnavi P Burli Dept. of General Medicine

Note : Please sign all the Notes

F/MRD/EPH/40

DOCTOR'S PROGRESS NOTES

Patient's Name : **Age :** 65Y **Sex :** F **HOSP. ID :** 2635136.

Consultant : GM - V

Date and Time	Examination and Treatment Notes
12/10/26 9 AM	C/S/B - GM V

Imp : 1. Acute Bronchitis
2. ? RA

O/E:
PR - 61 bpm
BP - 130/90 mm Hg.
SpO$_2$ - 98% @ RA

S/E:
CVS - S$_1$S$_2$ ⊕
RS - B/L AE⊕, NVBS⊕
Rt. ISA crepts⊕.
P/A - soft, NT
CNS - NFD.

Adv:
1. T. PAN 40 mg 1-0-1 x 5 day ✓
2. T. B.COMPLEX 0-1-0 x 15 dy ✓
3. T. NAPROXEN 500mg 1-0-1
4. T. PULMOCLEAR 1-0-1 ✓ x 1 week ✓
D4 5. T. AZEE 500mg 1-0-0 x 3 day ✓
6. Neb / DUOLIN \ BUDECORT } SOS

Note : Please sign all the Notes

F/MRD/EPH/40

EAST POINT HOSPITAL
Bidarahalli, Virgonagar Post, Bangalore - 560 049

DOCTOR'S PROGRESS NOTES

Patient's Name :

Age : 65y Sex : F HOSP. ID : 2035136.

Consultant : GM-5

Date and Time	Examination and Treatment Notes
23/5	7. T. NUCOKIA -P 1-0-1 8. T. SHELCAL -XT 0-1-0 ✓ V 15 dy ✓. 9. ophthalmology opinion. 10. To trace reports

Note : Please sign all the Notes

EAST POINT HOSPITAL
Bidarahalli, Virgonagar Post, Bangalore - 560 049

F/EPH/MRD/54

DIABETIC CHART

HOSP. No. : 202610180934

Patient's Name :

Age : 65yr Sex : ☐M/☐ IP No. : 2635136 Ward : FMW Bed :

DATE & TIME	BLOOD SUGAR FBS / RBS / PPBS	URINE ANALYSIS			MEDICATION	DOSE	ROUTE	SIGNATURE
		SUG	ALBUMIN	KETONE BODIES				
14/10/26 7am	RBS —	98mg/dl						

F/MRD/EPH/07

EAST POINT HOSPITAL
Bidarahalli, Virgonagar Post, Bangalore - 560 049

GRAPHIC (TPR) CHART

Name of Patient :
Sex : 65yrs
Age : F
Hosp. No. : 202610130934.
Consultant : GM

DATE	13/10/26	14/10/26	15/10/26	16/10/26	17/10/26		
NO. OF DAYS	1	D2	D3	D4	D5		
TIME	10 2 6	10 26 102 610	26 10 2 610	26 102 610	26 10 2 6 10		

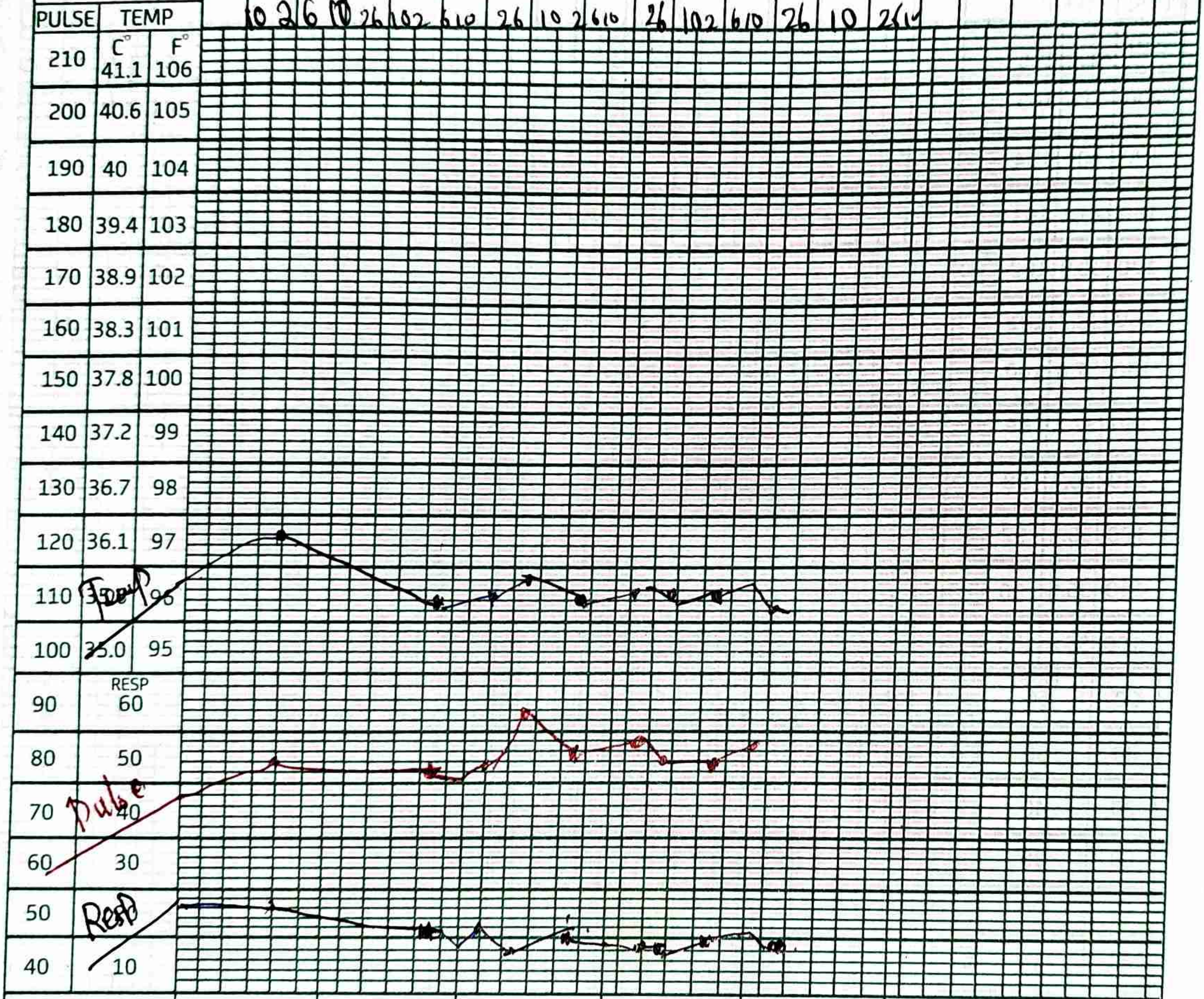

STOOLS							
URINE	Voided	voided	voided	voided	voided		
SPUTUM	-	-	-	-	-		
BATH	At Home	self	Self	Self.	Self		

NOTE : Please sign all the notes